Rickets evolution without treatment

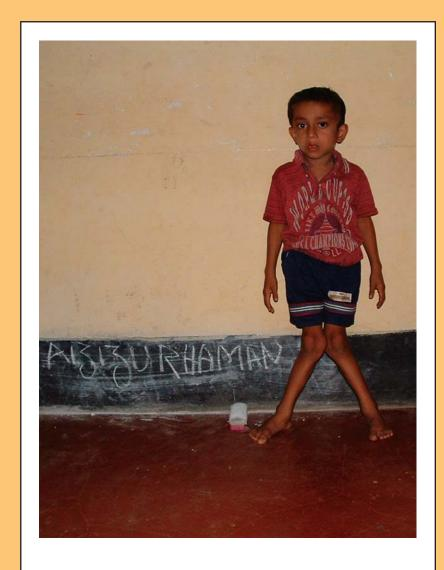

Aizizu (7 years)

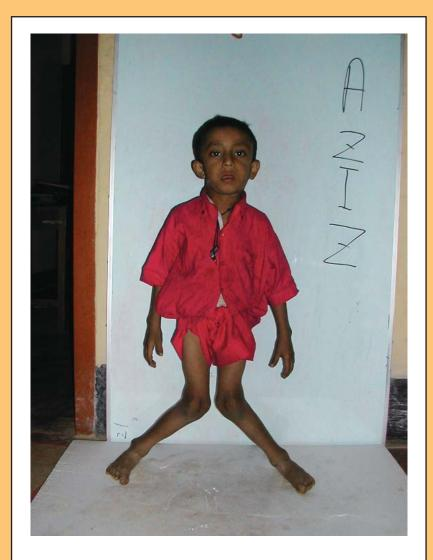

Aizizu (8,5 years)

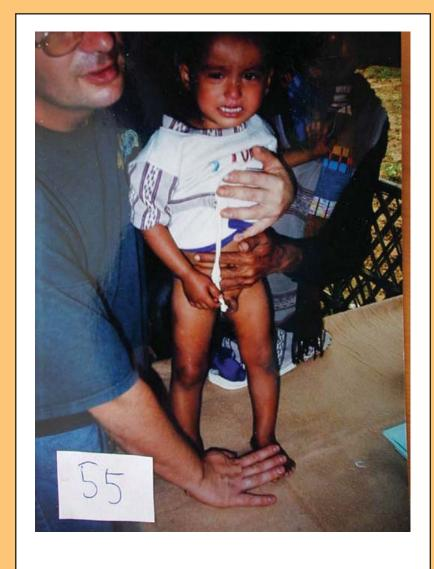

Jashim (3 years)

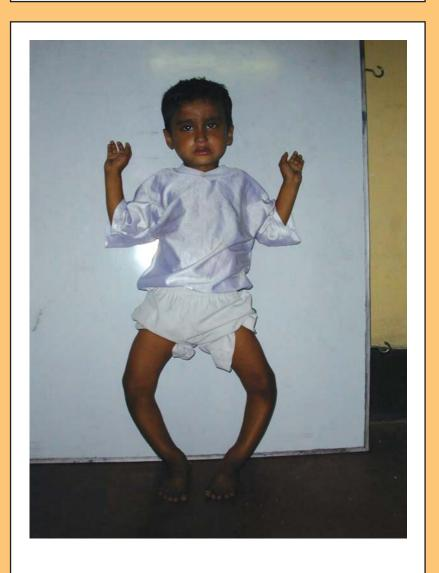

Jashim (5 years)





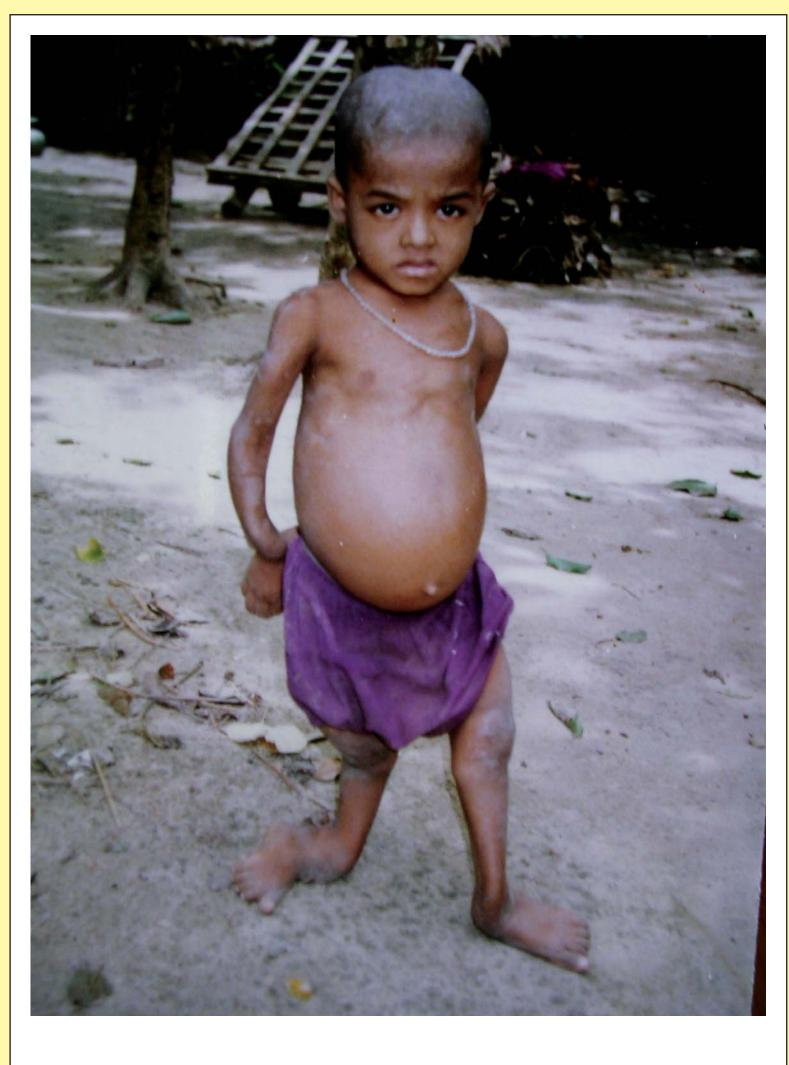

Robi (9 years old)











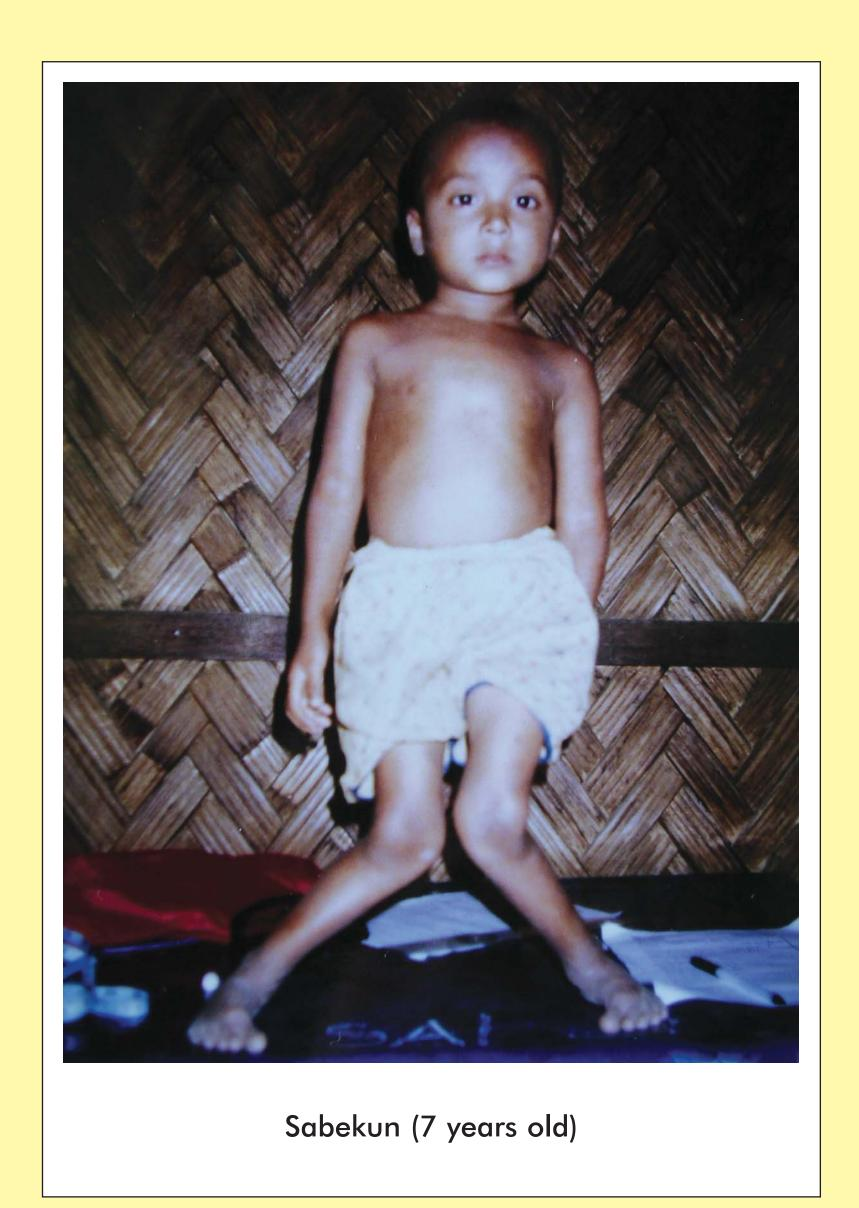





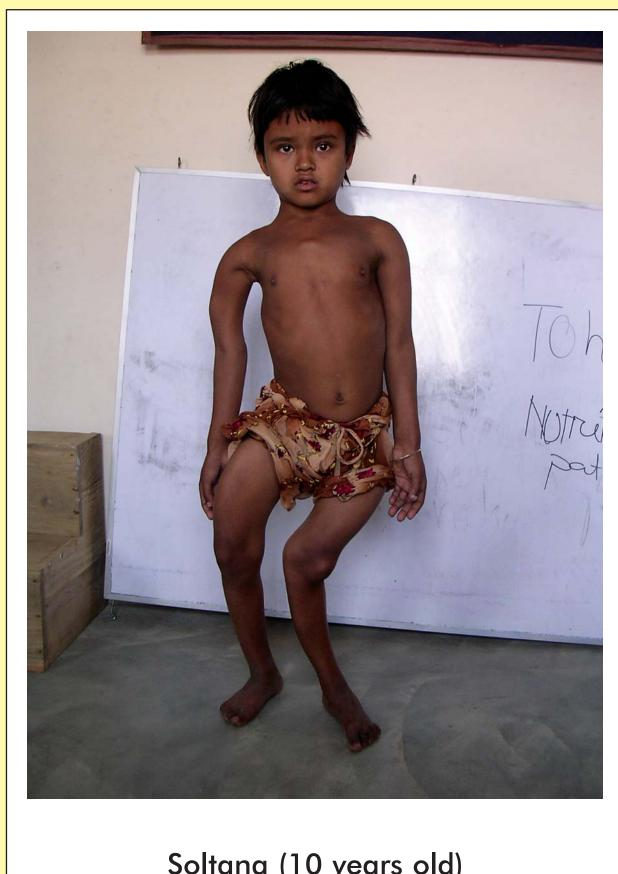

Soltana (10 years old)







(4 years old)





Improvement of the deformities with only nutritional treatment

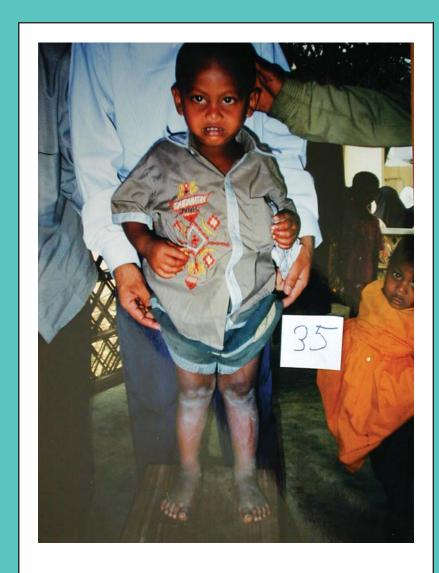

Rayan (4 years)

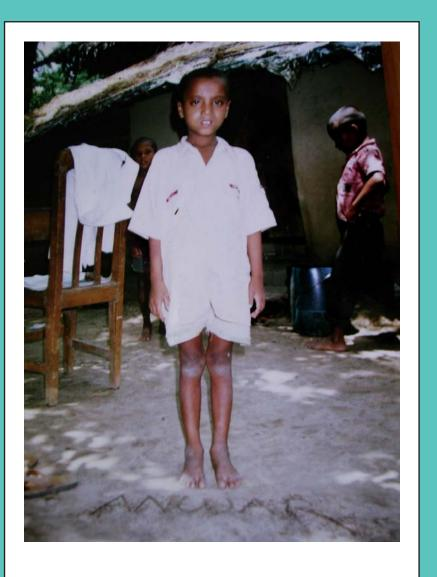

Rayan (7 years)

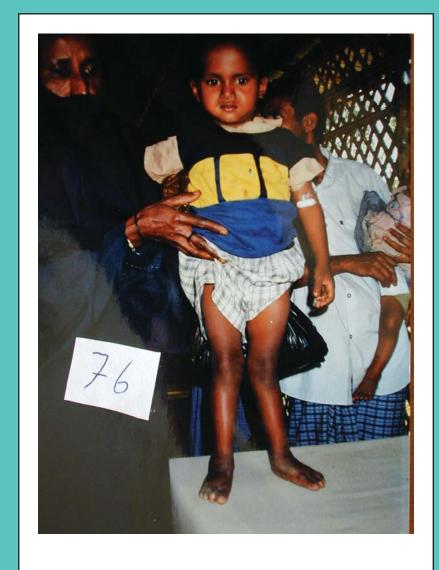

Baktia (3 years)

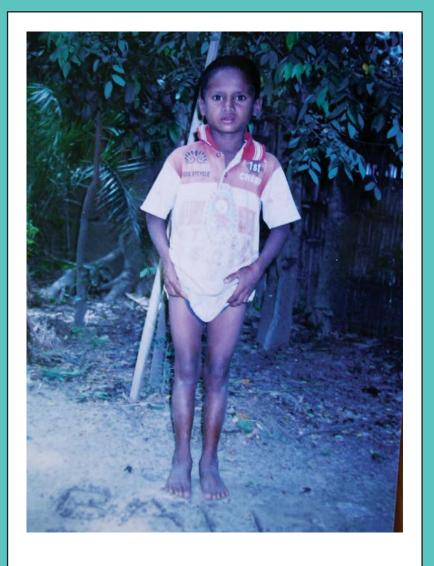

Baktia (6 years)





Improvement of the deformities with only nutritional treatment

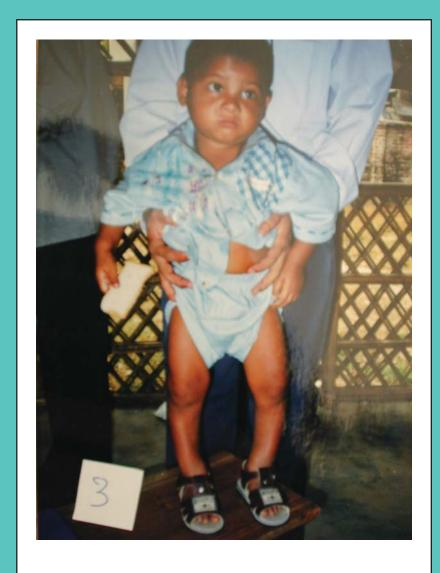

Azizul (3 years)

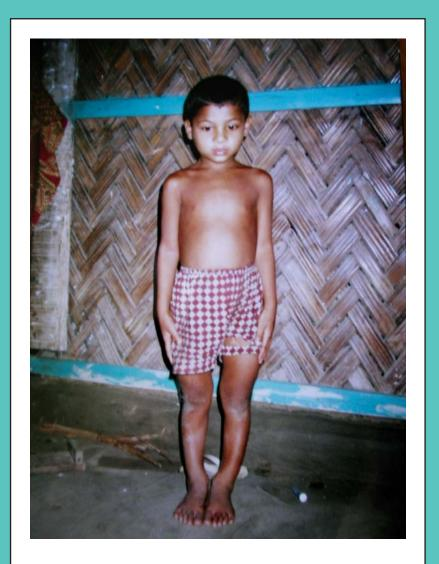

Azizul (6 years)



Liza (4 years)

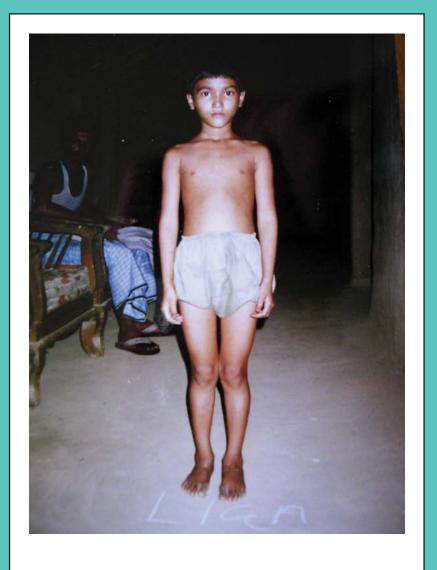

Liza (7 years)





Improvement of the deformities with medical treatment

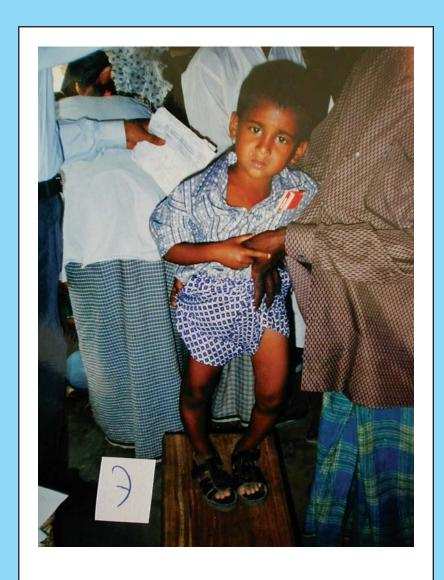

Tareque (3 years)

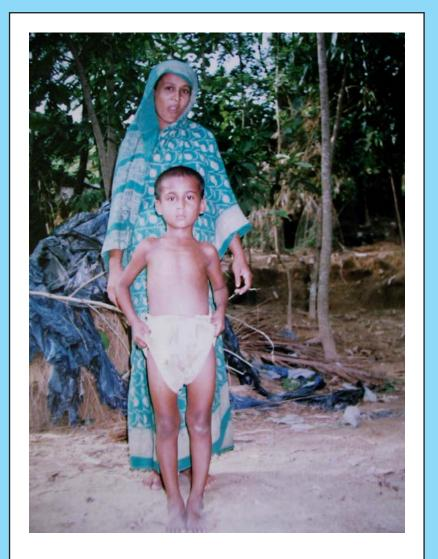

Tareque (6 years)



Taslima (4 years)

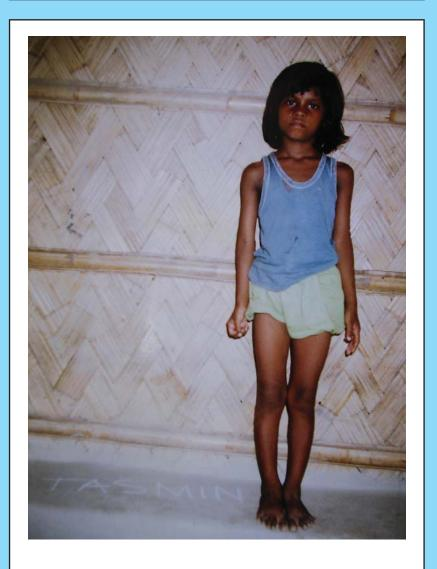

Taslima (7 years)





Improvement of the deformities with brace treatment

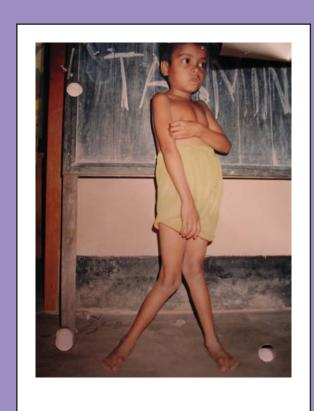

Tasmin (6 years)



Tasmin with brace



Tasmin (7 years)

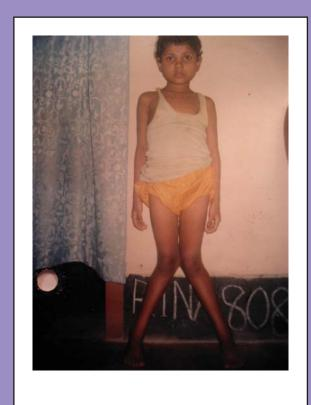

Rina (7 years)

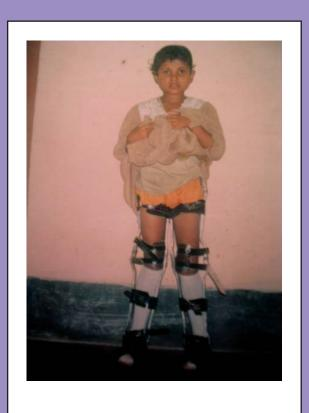

Rina with brace



Rina (7,5 years)





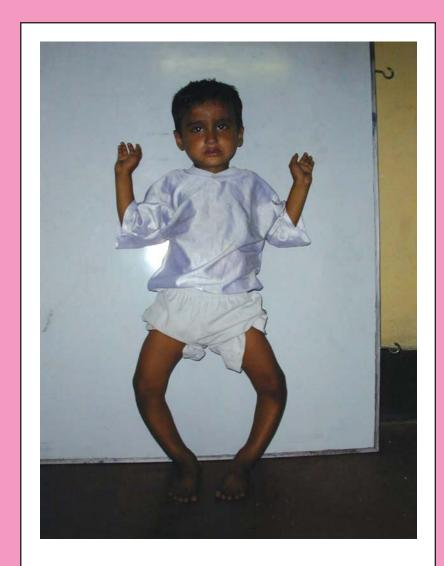

Jashim (6 years)

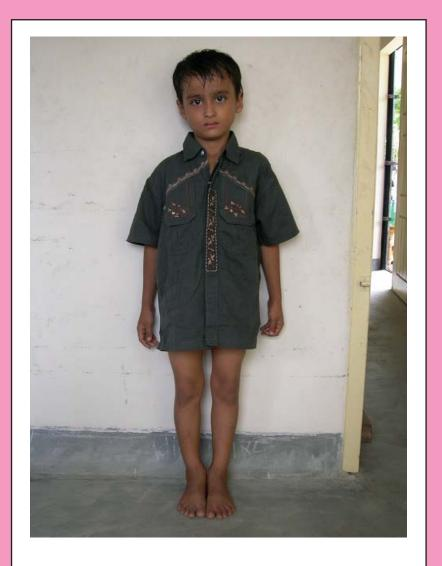

Jashim two years after operation

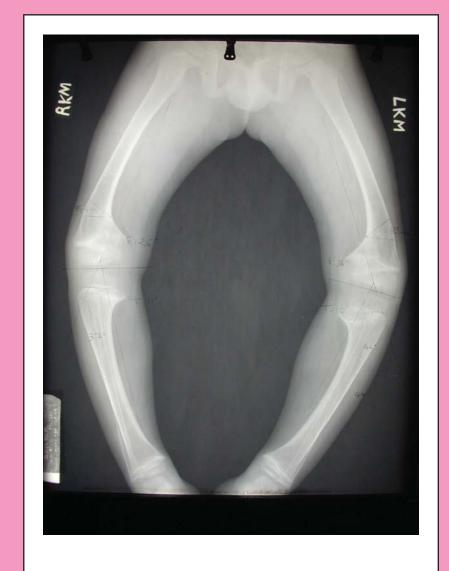

x-ray before operation

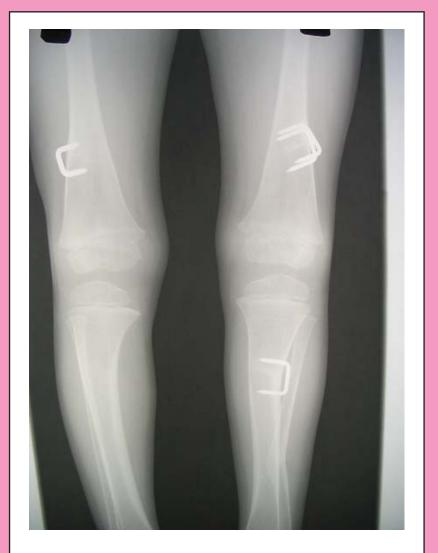

x-ray one year after operation







Jims (16 years)

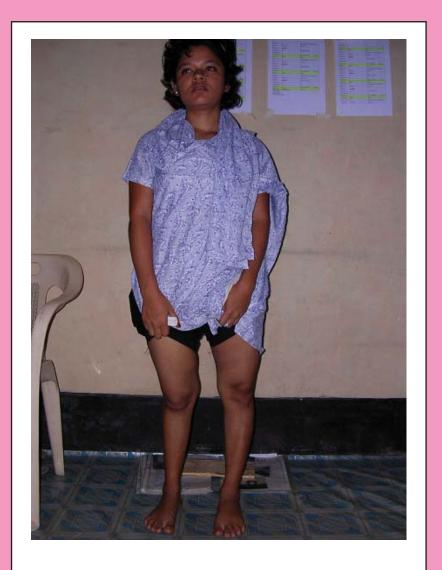

Jims one year after operation

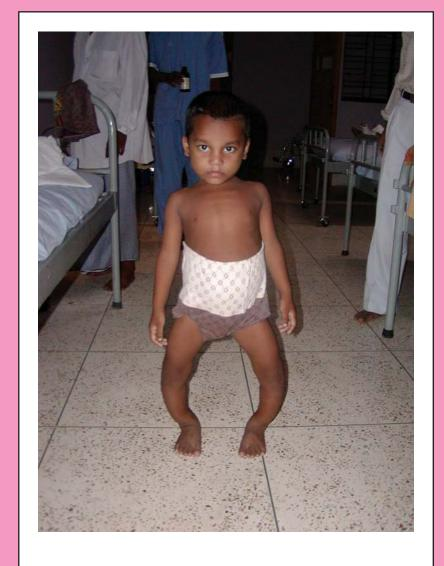

Minhaz (6 years)

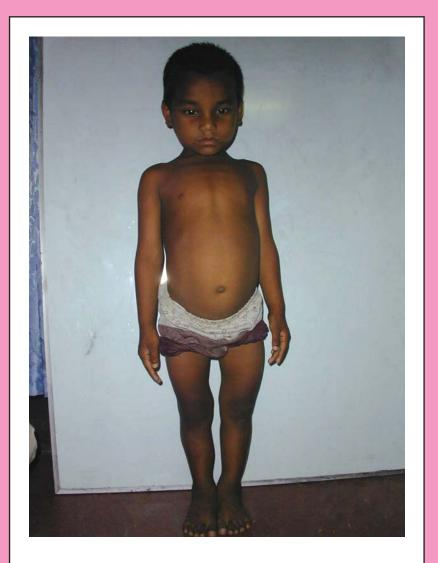

Minhaz one year after operation





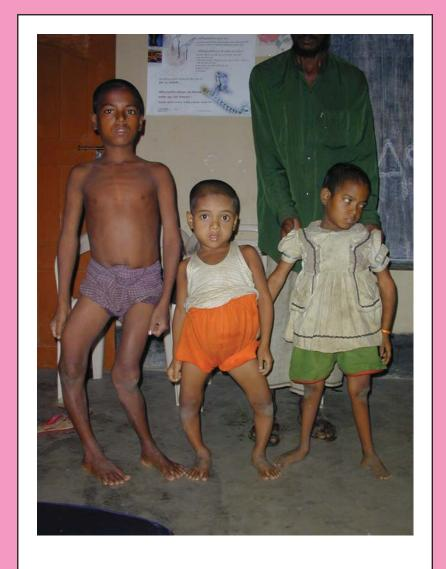

Abdu (15 years)

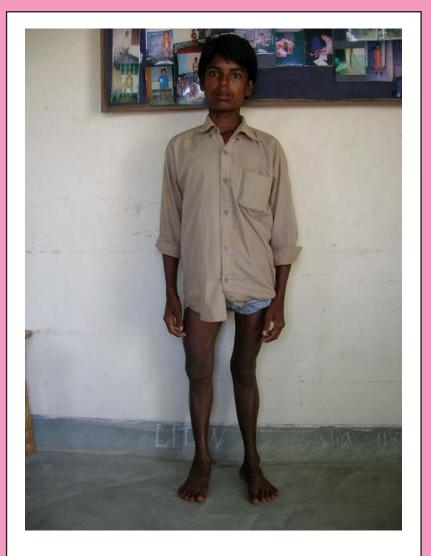

Abdu three years after operation

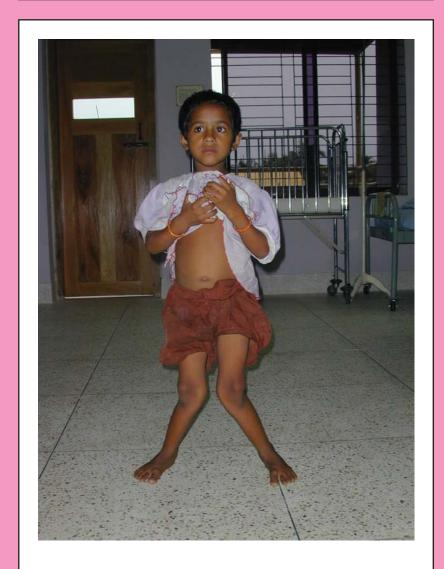

Rebacca (7 years)



Rebacca two years after operation





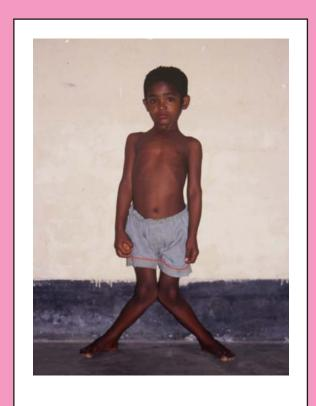

Yasmin (7 years)



Yasmin one year after operation



Moderate recurrence



Rosina (16 years)



Rosina one year after operation





Surgical treatment - epiphysiodesis

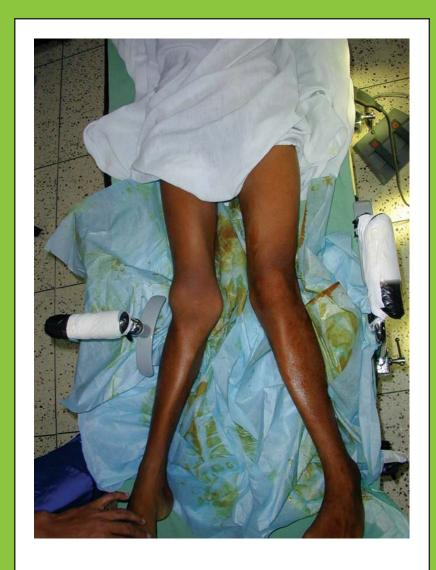

Gias (14 years)

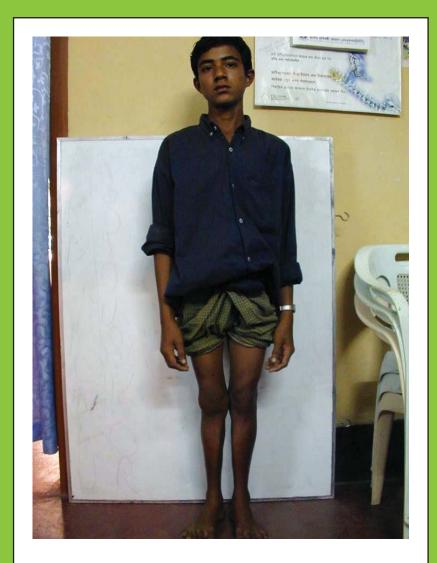

Gias two years after operation

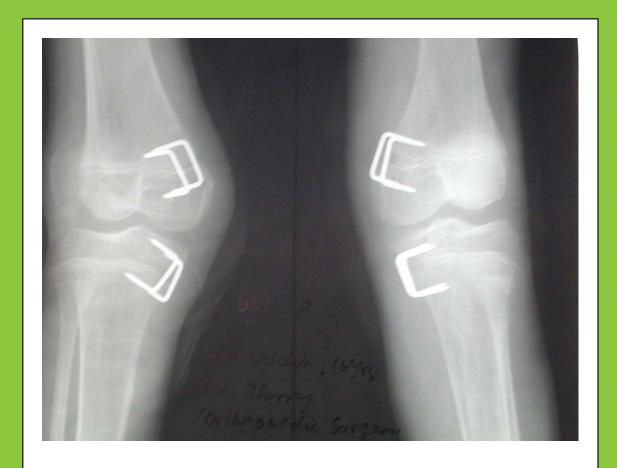

Asymmetric stop of the growth





Surgical treatment - epiphysiodesis



Murul (14 years)

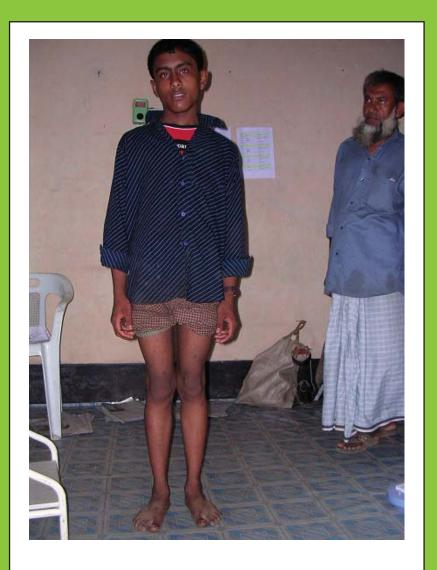

Murul one year after operation

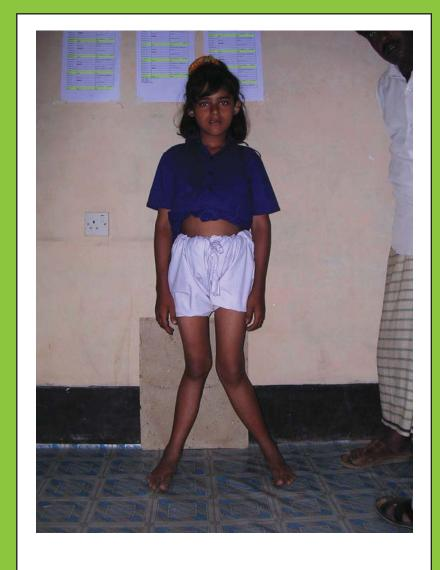

Ismatara (12 years)

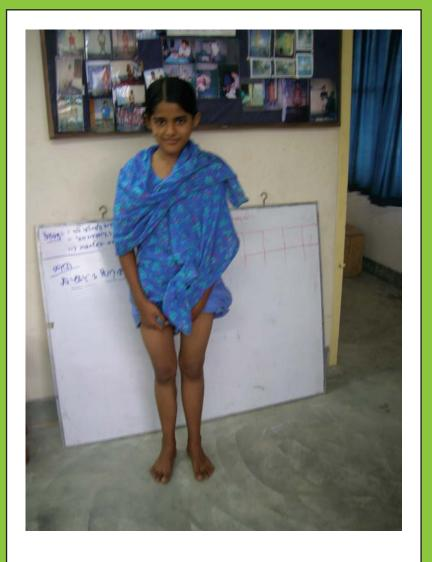

Ismatara two years after operation





Clinical deformities of rickets

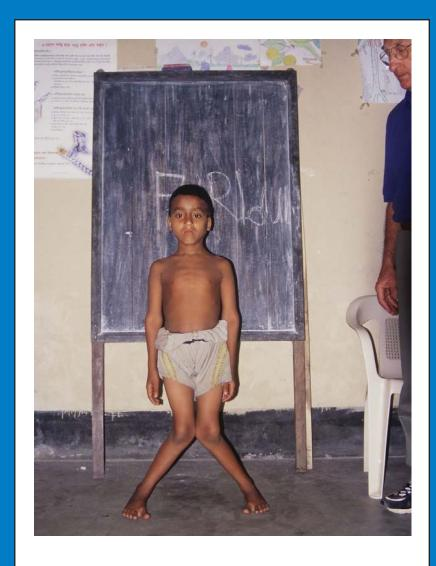

Genu-valgum

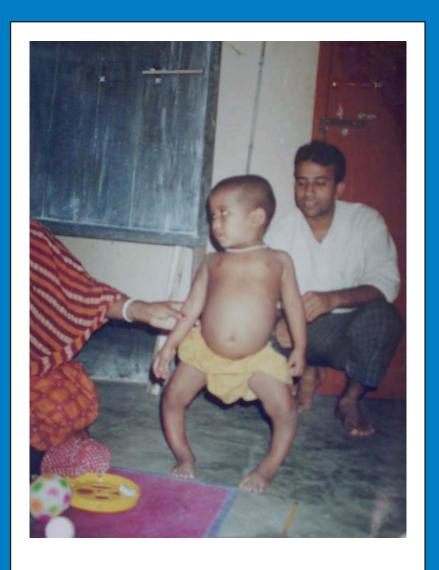

Genu-varum

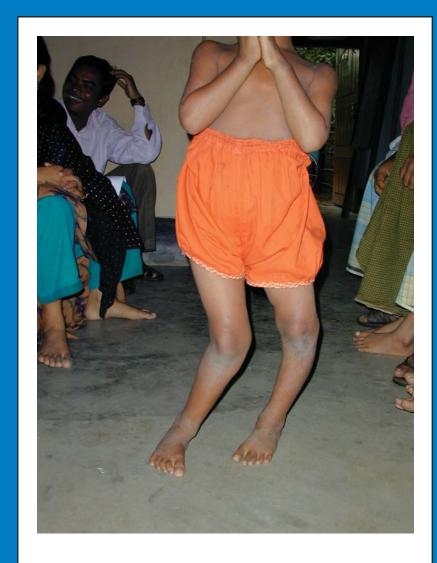

Blow wind



Fore cross





Benign rickets

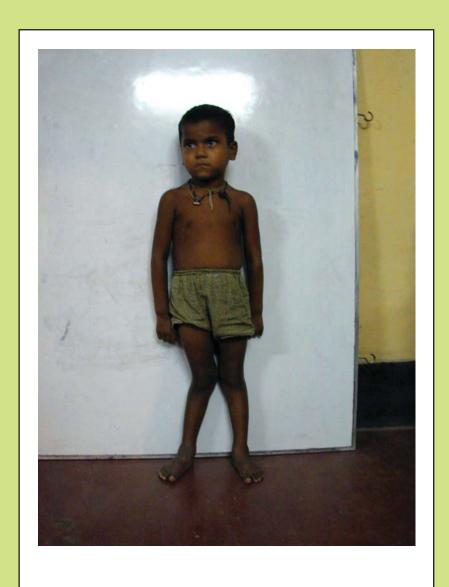

Nasima (5 years)

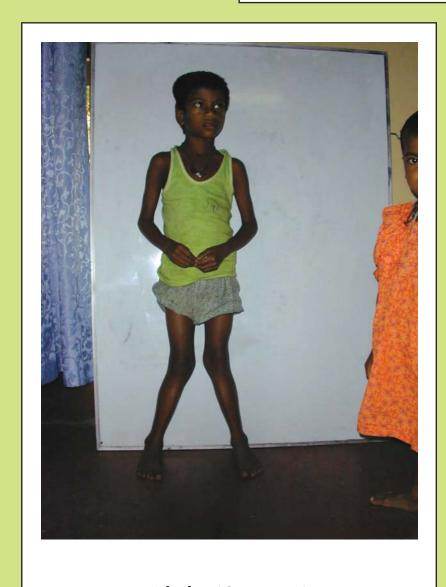

Abdu (9 years)

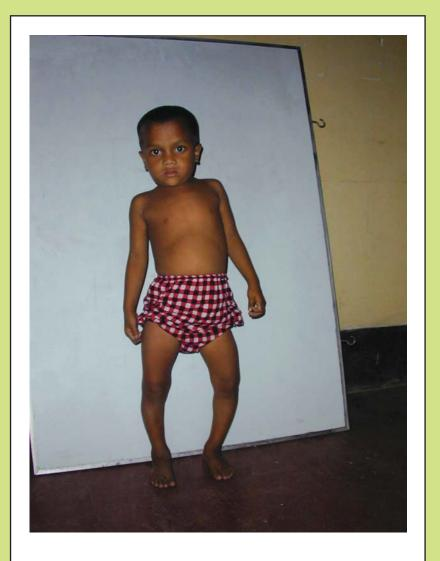

Mohamed (6 years)





Malignant rickets

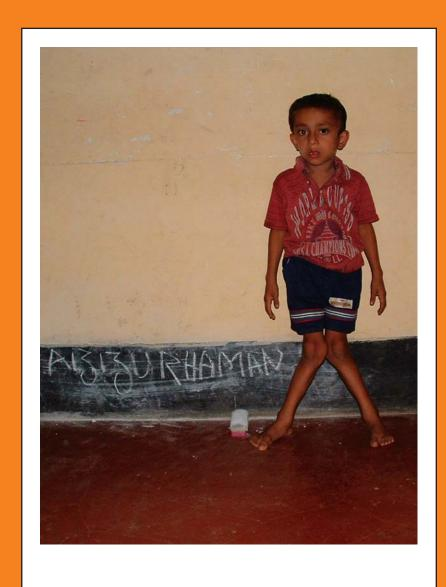

Aizizu (7 years)

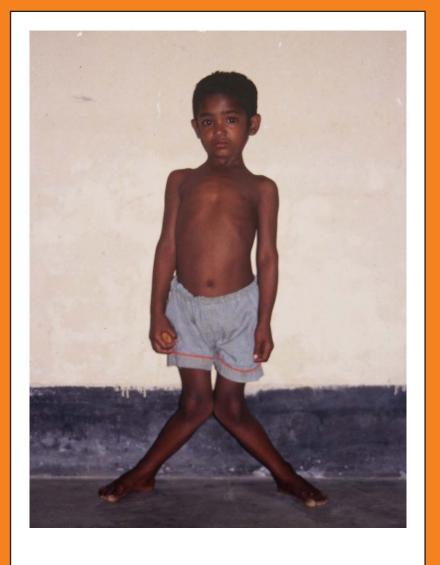

Yasmin (7 years)





Family of rickets children

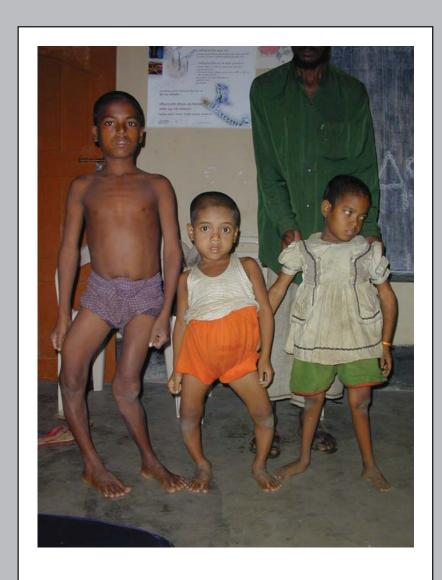

Abdu and his brother and sister



Zashim and his two brothers



